Surgical Access to Parapharyngeal Space Tumours - The Manipal Experience

P Hazarika, FRCS, R N Dipak, FICS, P Parul, MS, P Kailesh, MS,

Department of Otolaryngology - Head and Neck Surgery, Kasturba Medical College & Hospital, Manipal 576104, India

Summary

A few series of parapharyngeal space tumours have been reported earlier but recently not many series have been published in English literature. It is rare for any medical center, let alone an individual surgeon, to develop sufficient experience in evaluating these tumours. We present our experience in the treatment of 41 cases of parapharyngeal tumours from January 1992 to December 2001. FNAC, ultrasound and CT scan of the presenting mass was done in most of the patients as the main pre-operative work-up. The strategic location and extension of the tumour may occasionally alter the surgical approach for tumour excision.

Key Words: Parapharyngeal space, Transcervical, Cervicoparotid, Transmandibular

Introduction

The surgical access to parapharyngeal space tumours is limited and difficult. This is because it is a blind space enclosing important neurovascular structures with the tumour occasionally arising from the nerve sheath itself. In view of the above, a careful meticulous dissection is required via a safe approach like the cervical, the cervicosubmaxillary or the cervicoparotid approach. Mandibulotomy is an option for better exposure and is the individual surgeon's choice. Though few series have been earlier reported, recently not many reports are seen. We present our experience in 41 cases with the above approaches highlighting the use of CT scan, MRI, angiography, ultrasound and FNAC as a diagnostic tool. Attempts have also been made to correlate histopathologic report with surgical approach.

2001 of 41 cases with age range 7 to 67 years presenting with a parapharyngeal mass was taken up for the study. FNAC, ultrasound and CT scan (Figure 1a & 1b) with or without sialogram were done for diagnosis, localisation of the tumour and relation of the tumour to the neurovascular bundle. substraction angiography was done in cases where there was enhancement on CT Scan. Surgical approach was determined after assessing the type of tumour and location i.e. whether lying high or low in the parapharyngeal space and it's relation to the mandible. We adopted a cervical (Figure 2) or cervicosubmaxillary approach in case of neurogenic tumours and a cervicoparotid approach for salivary tumours, with or without mandibulotomy. The cervical approach was converted to a cervicosubmaxillary approach where the submandibular gland was removed for better tumour exposure. A mandibulotomy was done selectively for better exposure and to aid complete tumour removal (Figure 3).

Materials and Methods

A retrospective study from January 1992 to December

This article was accepted: 4 July 2003

Corresponding Author: P Hazarika, Department of Otolaryngology – Head and Neck Surgery, Kasturba Medical College & Hospital, Manipal 576104, India

Results and Analysis

The symptoms encountered are shown in Table I. The commonest symptoms were found to be lump in the throat and neck mass. FNAC was conclusive in 64.7% (22/34) and 86.36% (19/22) were true positive while correlating the FNAC findings with histopathology report of the excised tumour (Table I). The cervical approach was employed more commonly since it was found to be a versatile approach applicable to neurogenic, salivary and other tumours which in this study included osteolipoma, synovial sarcoma, paraganglioma, branchial cyst, malignant fibrous histiocytoma and mesenchymal chondrosarcoma. Mandibulotomy was done in ten cases of cervical approach, two of cervicoparotid and four of cervicosubmaxillary; of these seven were paramedian, seven angular and two lateral stair step. All the tumours reported to be malignant did not have skull base extension. In eight cases modified neck dissection was done where neck nodes were clinically palpable. All were negative on histopathology. In total, there were 37 benign tumors and 4 malignant tumors (Table I). The case of malignant fibrous histiocytoma and malignant schwannoma had steroid therapy and chemotherapy respectively besides a course of postoperative radiotherapy. Permanent sequelae as a result of surgery was present in 21.95% of cases. These include hoarseness, shoulder droop, Horner's syndrome and dysarticulation. Parotid fistula was present in two cases after salivary gland tumour excision that healed with conservative treatment. All the patients have good prognosis on 2 years to 7 years follow up except the patient with mucoepidermoid carcinoma who was lost to follow up. One case with preoperative vocal cord palsy improved after the tumour excision.

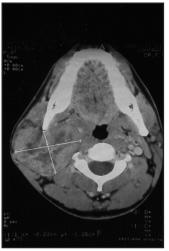

Fig. 1: CT scan with contrast

- a. Case No.34 Heterogeneously enhancing right parapharyngeal mass displacing the great vessels anteriorly.
- b. Case No.38 Left parapharyngeal mass showing peripheral enhancement and central necrosis.

Fig. 1a

Fig. 1b

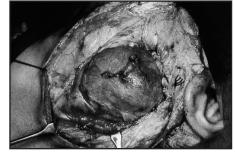

Fig. 2: Exposure of tumour by transcervical approach

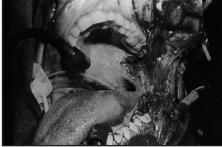

Fig. 3: Transcervical approach with mandibulotomy showing the parapharyngeal space post tumour removal

Table I: Symptoms encountered

			4								s l											
Complication							Hoarseness				Hoarseness Horner's syn. dysarticulation		Dysarticulation	Parotid fistula	•	Parotid fistula			Facial paralysis	Dysphagia		
RT/CT	+	+	+	-/-		+	+	+	+	+	+	+	+/+	+	+	-/-	4-	+	+	+	+	+
물				-	-	-	+				-		+	•		1	-		•		+	
Histopathology	Mucoepidermoid ca	Schwannoma	Pleomorphic adenoma	Schwannoma	Mali.Fib.Histiocytoma	Pleomorphic adenoma	Schwannoma	Schwannoma	Pleomorphic adenoma	Warthin's tumour	Schwannoma	Pleomorphic adenoma	Malignant Schwannoma	Warthin's tumour	Pleomorphic adenoma	Pleomorphic adenoma	Warthin's tumour	Branchial cyst	Pleomorphic adenoma	Schwannoma	Schwannoma	Schwannoma
Approach	СР	0	C+M	ပ	၁	C+M	CP+M(S)	C+M	CP	CP+M	O	СР	C+M(S)	CP	G.	CP	2	၁	CP	C+W	2	C+W
DOS	29-2-92	28-9-92	5-12-92	26-5-93	15-8-93	18-9-93	21-9-93	21-3-94	14-5-94	26-9-94	8-11-94	5-12-94	17-1-95	28-2-98	24-3-95	3-4-95	24-4-95	16-6-95	30-10-95	3-11-95	14-4-96	96-9-8
Presentation	Neck mass	Neck mass	Neck mass + FB sensation	Neck mass	Neck mass	Mass throat	Mass throat	Mass throat + voice change	Neck mass	Neck mass	Voice change	Odynophagia + mass in throat	Neck mass	Neck mass + ear block	Neck mass	Neck mass + dysphagia	Neck mass	Neck mass+ dysphagia	Lump in throat	Voice change	Lump in throat	Lump in throat +
FNAC	Inconclusive	Schwannoma	Pleomorphic adenoma	Schwannoma	Liposarcoma	Inconclusive	Inconclusive	Inconclusive	Pleomorphic adenoma	Warthins	Inconclusive	Pleomorphic adenoma	Schwannoma	Warthins	Pleomorphic adenoma	Oxyphil adenoma	Warthins	Branchial cyst	Pleomorphic adenoma	Schwannoma	Schwannoma	Inconclusive
Side	œ	œ		1	œ	٦	٦	1	Ж	ب	œ	~	_	œ	œ	_	7	_	œ	~	_	
Age/Sex	61/M	30/M	28/M	30/F	M//9	30/M	30/M	21/M	40/M	65/M	42/F	25/M	16/F	53/M	53/M	39/M	51/M	25/F	18/M	31/M	21/M	36/F
	0858156	0709137	0696938	0751818	0788368	0801169	0763342	0843188	0851745	0877429	0884295	0865756	0862453	0907214	0918107	0907214	0913288	0936763	0962919	0966914	0994963	1010276
Š	+	2	က		2	9	7	8	6	9	=	12	13	14	15	16	17	8	19	20	21	33

Complication	Hoarseness	Hoarseness	Dysarticulation		4	,	postembolisation (L) blindness + post op.(L) vocal cord palsy									(R) vocal cord palsy		a yang	Recurrence at jugular foramen and CP angle
RT/CT	+	+	+	-/-	-/-	+	-/-	-/-	-/-	-/-	-/-	-/-	+	+	+	-/-	+	-/-	+
Q		+	+	-	-		•		1	,	•	•			,		•	-	•
Histopathology	Schwannoma	Primary meningioma	Schwannoma	Schwannoma	Schwannoma	Paraganglloma	Paraganglloma	Myxold neurofibroma	Schwannoma	Pleomorphic adenoma	Synovial sarcoma	Schwannoma	Pleomorphic adenoma	Schwannoma	Osteolipoma	Schwannoma	Paraganglioma	Mesenchymal chondrosarcoma	Schwannoma
Approach	c(s)	C+M(S)	C+M(S)	ပ	C	C+M	C+M	C+M(S)	C	C+M	O	O,	유	O	C+M	O	၁	(s)o	C+M
SOO	24-6-96	5-2-97	28-4-97	31-1-98	18-12-97	8-8-00	24-5-01	23-6-01	12-7-01	19-1-00	18-11-00	27-1-00	23-10-00	3-2-00	16-11-99	29-4-99	20-3-01	18-6-98	2-3-00
Presentation	Neck mass + dysphagia	Neck mass+dysphasgia	Lump in throat	Neck mass	Neck mass	Dysphagia+L Vocal cord palsy	Neck pain		neck swelling + horners syndrome	Swelling in throat + ear block	Neck swelling+otalgia	10&12 palsy + neck swelling	Neck swelling	Neck pain + vocal cord palsy	Dysphagia+tinnitus	Lump in throat neck pain	Neck swelling	Epistaxis	Neck swelling XII & X palsy
FNAC	Schwannoma	Inconclusive	Schwannoma	Schwannoma	Schwannoma		1	Inconclusive	Inconclusive	Benign mixed salivary tumour	•	Inconclusive	•	Inconclusive	Inconclusive	•	-	-	Schwannoma
Side	7	R	æ		7		ר	ď	œ	22	œ	œ	٦	œ	~	œ	_	œ	
Age/Sex	30/F	30/M	45/F	23/M	32/F	32/F	43/F	20/M	36/M	∴33/M	25/F	25/M	26/F	24/M	17/F	23/F	44/F	7/F	44/M
Hosp. No.	1007750	0763342	1074518	1137995	1118580	1324203	1388485	1394333	1366870	1355027	1350229	1289798	1210898	1284355	1274688	1231775	1376480	1165896	1294830
S. S.	23	24	22	76	27	28	29	30	31	32	33	34	32	36	37	38	33	40	41

Hosp.No.= Hospital No. ND = Neck Dissection
$$\begin{split} R = Right & L = Left \\ S = Submaxillary \end{split}$$

CP = Cervicoparotid RT = Radiotherapy

M = Mandibulotomy C = Cervical CT = Chemotherapy

Discussion

The parapharyngeal tumours are rare tumours of the head and neck where benign tumours are more common than malignant tumours. Most of the patients present with a neck mass^{1,2,3}. The other symptoms reported are vague swallowing problems, incidental finding, previous tonsillectomy, upper airway obstruction, painful throat, unilateral tinnitus, trismus¹, dysarthria³, glossopharyngeal neuralgia-asystole due to neural irritation⁴ and cranial nerve palsies⁵. Pain, trismus or cranial nerve palsies often suggest malignancy5. FNAC is an important diagnostic tool to know the nature of the tumour (benign or malignant) and the origin of the tumour. This helps to plan the treatment modality of conservative surgery in benign and a more radical approach in malignant tumours. The non conclusive reports bring diagnostic dilemma, and the possibility of false positive results make treatment planning difficult. An ultrasound or CT scan guided FNAC may be attempted in such cases. Confirmation with a fresh frozen pathological diagnosis is ideal. FNAC was found reliable for diagnosis of pleomorphic adenomas'. In view of the above, a background of other investigations like sialogram and ultrasound besides a CT scan may occasionally aid planning of surgery. Sailogram is helpful in the early diagnosis of deep lobe tumours by identifying a space filling defect⁶ and should be done in conjunction with CT scan to differentiate parotid from extraparotid tumours7. In the present series, CT scan was found to be most practical and informative diagnostic tool. Usually, the scan findings correlates well with the operative findings^{2,8}. However, CT scan is not free of error even with expert interpretation. In the series of Carrau et al, CT scan correctly assessed tumours of salivary gland origin in 88%, misdiagnosed a minor salivary gland tumour and did not define origin in another². In lesions larger than 4 cms in diameter, the fat plane between parotid and extraparotid salivary lesions is difficult to identify7, making it difficult to determine the tumour origin i.e. minor salivary gland or parotid gland⁵. In these cases, transverse thin sections of T1 weighted MR images may prove useful. Occasionally, malignant parotid tumors, though rare, when small may appear identical to benign lesions8. Since glomus tumour, neuroma and minor salivary gland tumour have varied enhancement patterns with either a nonhomogenous or homogenous internal architecture, they are often indistinguishable⁷. In such cases angiography is said to yield a correct diagnosis. In the present series, majority of the tumours were neurogenic accounting to 43.9%, salivary gland

tumours were 34.15% and miscellaneous 21.95%. A similar finding is noted in a series of 51 cases by Carrau et al where 57% were neurogenic, 30% salivary gland tumours and 13% other tumours². Contrary to this in some series^{5,8,9,10,11}, the salivary gland tumours outnumbered the neurogenic and other tumours. Rare tumours like synovial sarcoma¹², osteolipoma, meningioma⁵ and malignant fibrous histiocytoma¹ as in our series have also been reported.

The surgical approach for excision of parapharyngeal tumour is predicted on several variables namely, prior knowledge of the histological diagnosis, goals regarding neural preservation, whether the tumour is amenable to embolisation and attempts at cure³. The intraoral approach has the advantage of no external scar, no mandibulotomy and no tracheotomy. Blind excision by this approach of a tumour as big as 5 - 6.5 cms has been reported1. In a series of 101 cases by McIlrath et al in which the intraoral approach was used in eight cases of neurogenic tumour, the external carotid artery was ligated prior to tumour excision in seven cases11. The intraoral approach has not been part of this study in view of the inherent dangers, but may be used in conjunction with the cervical or cervicoparotid approaches.

The cervical approach is preferred for poststyloid masses and transparotid approach for deep lobe parotid tumours². Various surgeons have reported the use of cervical approach in most of their cases^{5,13,14,15}. This was due to the fact that by this approach one finds good exposure, vascular control and access to surrounding structures but more importantly the reduced risk of post-operative complications. cervicosubmaxillary approach, in which the submandibular salivary gland is removed or reflected superiorly to allow better access to the antero-inferior aspect of the parapharyngeal space, offers the same benefit as the cervical approach. The transcervical approach was employed in transcervicosubmaxillary in 17.1% and transparotid in 24.4% of cases in the series reported by Carrau et al² which in our series is 51.9%, 14.8% and 33.3% respectively. The commonest approach used have been the cervical approach.

A mandibulotomy may be done following the cervical or cervicoparotid approaches where exposure or access is difficult. A mandibulotomy has been advocated for extensive tumours⁵, those that require a radical approach¹ and for malignant tumours^{1,16}. It has also

ORIGINAL ARTICLE

been indicated for large or highly vascular extraparotid tumours particularly those extending to skull base¹⁶. Olsen K.D. finds mandibulotomy necessary in only 10% of cases⁵. Though mandibulotomy may not been required for tumour as large as 11x9x9 cms¹, however, the removal of large tumours without division of the mandible remains a blind procedure which increases the possibility of tumour rupture and spillage in an inaccessible area¹⁷.

Most of the osteotomies that have been described are sited at the angle or body of the mandible and have the disadvantage of sectioning the inferior alveolar nerve. The need for mandibulotomy has overcome the limitation of this nerve sectioning as the nerve function returns to normal in most cases within one year¹⁸. The post operative complications are most commonly reported in the tumours of neurogenic origin. Though meticulous dissection may be done for these tumours it may not be possible to preserve the nerve if it is too thin or splayed out. Complications due to severance of nerves like vagus nerve^{5,15}, spinal accessory nerve^{2,19}, hypoglossal nerve^{5,20} and cervical sympathetic chain¹⁴ have been reported. The cut end of the spinal accessory nerve may be sutured5. Greater auricular nerve grafting of the severed nerve gives good results except for cervical sympathetic chain. It is said that Horner's syndrome is a frequent postoperative sequelae in the treatment of schwannoma of cervical sympathetic chain despite preservation of the sympathetic chain and this neurological impairment is usually asymptomatic¹⁴. In the present series, post-operative complications of aspiration, hoarseness and dysphagia seen in one case of malignant paraganglioma has been treated with vocal cord medialisation and cricopharyngeal myotomy after one year of conservative treatment with good results.

Conclusion

It is prudent for the surgeon to adopt that approach with less tissue and nerve manipulation, which does not compromise exposure and tumour accessibility. FNAC is a cost-effective investigation, which can help determine the surgical approach based on origin and nature of the tumour. More importance is given to the cervical approach due to it's flexibility and no facial nerve manipulation. The cervicoparotid approach is most appropriate for deep lobe parotid tumours. Mandibulotomy is the best option where access is limited but is not a prerequisite for tumour removal. Complications are mainly due to the nature and the type of tumour and are more common in the tumours of neurogenic origin. However, inadequate surgical exposure may also be a risk factor in injuring the vital structures. Hence, proper selection of the surgical approach is very much advisable.

References

- Allison RS, Van Der Waal I, Snow GB: Parapharyngeal tumours a review of 23 cases. Clin Otolaryngol 1989; 14: 199-203.
- Carrau RL, Myers EN, Johnson JT: Management of tumours arising in the parapharyngeal space. Laryngoscope 1990; 100: 583-89.
- Pensak ML, Gluckman JL, Shumrick KA. Parapharyngeal space tumours: An algorithm for evaluation and management. Laryngoscope 1994; 104: 1170-173.
- Sobol SM, Wood BG, Conoyer JM: Glossopharyngeal neuralgia - Asystole syndrome secondary to parapharyngeal space lesions. Otolaryngol Head Neck Surg 1982; 90(1): 16-19.

- Olsen KD: Tumours and surgery of the parapharyngeal space. Laryngoscope 1994; 104: 1-27.
- Baker DC, Conley J: Surgical approach to retromandibular parotid tumours. Ann Plastic Surgery 1979; 3(4): 304-14.
- Som PM, Sacher M, Stollman AL, Biller HF, Lawson W: Common tumours of the parapharyngeal space: Refined imaging diagnosis. Radiology 1988; 169: 81-85.
- Carr RJ, Bowerman JE: A review of the tumours of the deep lobe of the parotid salivary gland. Br J Oral Maxillofac Surg 1986; 24: 154-68.
- 9. McIlrath DC, ReMine WH: Parapharyngeal tumours. Surg Clin North Am 1963; 43: 1041-47.

- Maran AGD, Mackenzie IJ, Murray JAM: The parapharyngeal space. J Laryngol Otol 1984; 98: 371-80.
- 11. McIlrath DC, ReMine WH, Devine KD, Dockerty MB: Tumours of parapharyngeal region. Surg, Gynecol Obstet 1963; 116: 88-94.
- 12. Hazarika P, Shah P, Pujary K, Balakrishnan R: Synovial sarcoma of the head and neck. A report of three cases. Indian Journal of Otolaryngology Head and Neck Surgery 1999; 51(4): 36-41.
- Bass RM: Approaches to the diagnosis and treatment of the tumours of the parapharyngeal space. Head Neck Surg 1982; 4(4): 281-89.
- Myssiorek DJ, Silver CE, Valdes ME: Schwannoma of the cervical sympathetic chain. J Laryngol Otol 1988; 102: 962-65.
- Kumar A, Hazarika P, Kapadia RP: Neurogenic tumours of the parapharyngeal space in the paediatric age group. Int J Pediatr Otolaryngol 1991; 22: 195-200.

- Som PM, Biller HF, Lawson W: Tumours of the parapharyngeal space: Preoperative evaluation, diagnosis and surgical approaches. Ann Oto Rhino Laryngol 1981; 90: 13-15.
- Flood TR, Hislop WS: A modified surgical approach for parapharyngeal space tumours: use of the inverted "L" osteotomy. Br J Oral Maxillofac Surg 1991; 29: 82-86.
- Pinsolle J, Siberchicot F, Emparanza A, Caix P, Michelet FX: Approach to the pterygomaxillary space and posterior part of the tongue by lateral stair-step mandibulotomy. Arch Otolaryngol 1989; 115: 313-15.
- 19. Gore DO, Rankow R, Hanford JM: Parapharyngeal neurilemmoma. Surg, Gynecol Obstet 1956; 103: 193-201.
- McCurdy JA, Hays LL, Johnson GK: Parapharyngeal neurilemmoma of the hypoglossal nerve. Laryngoscope 1976; 86(5): 724-27.