ULTRASOUND OF THE COLD THYROID NODULE

AHMAD KAMAL ALIF FREDA MEAH

INTRODUCTION

110 patients with thyroid nodules were examined by ultrasound during the period from April 1981 to June 1983. All patients had thyroid isotope scans which showed cold nodules. Subsequent surgery was performed in each case and histology of the lesions identified. Prior to the introduction of ultrasound the only useful preoperative diagnosis was made by thyroid scintiscanning.¹ The present study was done primarily to determine the nature of the nodules. Miskin and Rosen² concluded that ultrasound was undoubtedly the most useful examination to distinguish solid from cystic thyroid nodules. A further attempt of this study was to determine the incidence of malignancy in the solid lesions. Damascelli et al.,³ suggested that ultrasound could be useful in distinguishing benign from malignant lesions, although Thijs⁴ found it difficult on ultrasound alone to differentiate benign from malignant solid nodules.

MATERIALS AND METHOD

A Philips Sonodiagnost 50 Contact Compound scanner was used. Miskin² suggested the use of

Radiology Department Freda Meah Surgery Department Faculty of Medicine Universiti Kebangsaan Malaysia Kuala Lumpur

Ahmad Kamal Alif

2.5 and 5 megahertz probes; and in our series 3.5, 5 and 8 megahertz probes were employed. All these transducers were pointed and producing narrow, pulsedecho beams. Generally serial transverse and longitudinal sections were made by direct scanning method, as suggested by Goldberg,⁵ Taylor⁶ and Miskin.² High resolution real-time ultrasonograms can also be obtained using the technique described by Scheible,⁷ but such a technique was not employed in the present study.

Fig. 1 shows the position of the patient during the scanning procedure. The neck was hyperextended on a support and small nodules with smooth surfaces were scanned in a single continuous sweep. Large, irregular nodules required some modification in scanning techniques, especially in the transverse sections. In such cases, we would commence scanning from the midline. Half the gland was scanned, and a complete picture of the whole gland in section was made by scanning the other half after freezing the first image. During scanning, the patient was told to remain still and swallowing was not permitted. Midline markers and sternal notch positions were then indicated on the images and these were recorded either as polaroid or multiformat images.

Transverse sections of typical thyroid lesions such as a cyst (Fig. 2), thyroid adenoma (Fig. 3) and haemorrhage into an adenoma (Fig. 4) are shown.

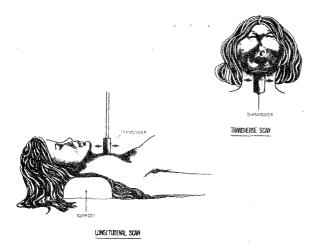

Fig. 1 The positions and directions of the transducer in longitudinal and transverse sections.

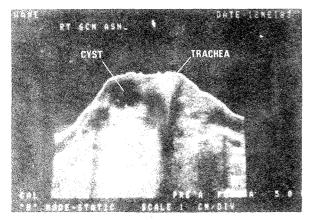

Fig. 2 A right lobe cyst is demonstrated. The trachea is shifted to the left.

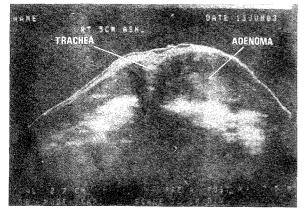

Fig. 3 This figure shows a left thyroid adenoma. The trachea is shifted to the right.

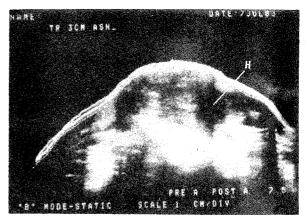

Fig. 4 This figure shows haemorrhage (H), into a left thyroid adenoma. The patient complained of pain at the site of swelling.

RESULTS AND DISCUSSION

From Table I, it can be seen that the majority of the cystic lesions are benign (92.7%), while only 24.6% of the solid lesions are malignant. Fujimoto et al.⁸ found that 12.5 - 32% of solid thyroid lesions, which were isotopically cold, were malignant.

Among the benign lesions, adenoma formed the majority (55.5%), followed by cysts (20.9%) and nodular goitre (5.5%). Leopold,⁹ in his series

TABLE ISUMMARY OF RESULTS*

Lesions which are solid on ultrasound	No. of patients	%
Benign lesions	52	75.4
Malignant lesions	17 [']	24.6
Total	69	100.0
Lesions which are cystic on ultrasound	No. of patients	%
Benign lesions	38	92.7
Malignant lesions	3	7.3
Total	41	100.0

No. of patients with cold thyroid nodules on isotope scans = 110.

No. of Patients	% of total
61	55.4
23	20.9
6	5.5
17	15.5
2	1.8
. 1	0.9
	61 23 6 17 2

TABLE II HISTOLOGICAL TYPES

TABLE IV DISTRIBUTION OF MALIGNANT THYROID LESION BY AGE, RACE AND SEX

	Malay M F		Chinese M F		Indian	
Age (yrs)					M	F
10 - 19						
20 - 29		6				
30 - 39		1	2			1
40 - 49		1				2
50 - 59						1
60 - 69		2		1		
70 - 79			1			
80 – 8 9			1	1		
Total	<u>.</u>	10	4	2		4

of cold nodules reported 60% adenomas and 20% cysts.

There were 17 cases (15.5%) of papillary carcinoma in our series, and only 1.8% follicular carcinoma. Only one case of anaplastic carcinoma was encountered. Out of the total of 110 cases, 90 cases or 81.8% were benign and only 18.2% were malignant. (Table II).

The following two tables show the distribution of the cases by age, race and sex (Table III) as well as the distribution of malignant thyroid lesions by age, race and sex (Table IV).

TABLE III
DISTRIBUTION OF CASES BY
AGE, RACE AND SEX

Age (yrs)	Malay		Chinese		Indian	
	М	F	M	F	М	F
10 - 19	1	2	_	_	-	1
20 - 29	1	21	1	_	_	4
30 - 39	2	19	3	_	_	4
40 – 49	1	5	1		_	6
50 – 59	1	1	_		_	1
60 - 69		3	1		-	1
70 – 79			1			_
80 - 89	-		1		-	
 Total	6	51	8			17

Note: M - male; F - female

Note: M - male; F - female

From the above tables, it is seen that the majority of the patients were in the 20 - 50 year age groups. Of the malignant lesions, although the majority were again in the 20 - 50 year age groups, five patients belonged to the 60 - 90 year age groups. 16.6% of the Malays and Chinese patients, respectively, and 23.5% of the Indians in this series, had malignant thyroid lesions. It is interesting to note that among the Chinese, four of the six patients with carcinoma were males. There were no Indian male patients in our series.

CONCLUSIONS

Ultrasound provides a simple and quick differentiation between solid and cystic thyroid nodules. Accurate localisation and measurement of lesions can be made at the time of examination. Although it is difficult to distinguish benign from malignant lesion on ultrasound alone, it is found that the majority of the cold thyroid nodules turn out to be benign. In our series, the malignant lesions form only 18.2%, conforming to the figures found in most series.

The appearance of benign cystic lesions on ultrasound are typical. Solid lesions which show irregular or ill-defined walls, and which show low echogenicity, tend to favour malignancy. It is hoped that early diagnosis of thyroid cancers can be made, but a combination of diagnostic modalities such as ultrasound, isotope imaging, and xeroradiography are certainly required to achieve this aim.

ACKNOWLEDGEMENT

I would like to thank Encik Alias bin Manaf of Jabatan Illustrasi Perubatan, UKM, for preparing the prints, and Cik Ramizah Che Rose for typing the manuscripts.

REFERENCES

- ¹Groesbeck H P. Evaluation of routine scintiscanning of non-toxic thyroid nodules. The preoperative diagnosis of thyroid carcinoma. *Cancer* 1959; 12: 1-5.
- ²Miskin M, Rosen I B, Walfish P G. Ultrasonography of the thyroid gland. *Rad Clin N Am* 1975; 13(3): 479-491.

- ³Damascelli B, Cascielli T, Livraghi T, et al. Preoperative approach to thyroid tumours by a two-dimensional pulsed echo technique. Ultrasonics 1968; 6: 242-243.
- ⁴Thijs L G. Diagnostic ultrasound in clinical thyroid investigation. J Clin Endocrinol Metab 1971; 32: 709-716.
- ⁵Golberg B B, Pollack H M. Ultrasonic aspiration transducer. *Radiology* 1972; 102: 187-189.
- ⁶Taylor K J W, Carpenter D E, Barret J J. Greyscale ultrasonography in the diagnosis of thyroid swellings. *J Clin Ultrasound* 1974; 2: 327-330.
- ⁷Scheible W, Leopold G, Woo V, *et al.* High resolution real-time ultrasonography of thyroid nodules. *Radiology* 1979; 133: 413.
- ⁸Fujimota Y, Oka A, Omoto R, *et al.* Ultrasound scanning of the thyroid gland as a new diagnostic approach. *Ultrasonics* 1967; 5: 177-180.
- ⁹Leopold G R. Ultrasonography of superficially located structures. *Rad Clin N Am* 1980; 18(1): 161-173.